



INVESTIGATIVE RESEARCH



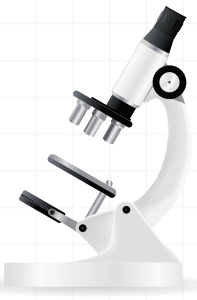

Investigative Research

*Test cases conducted by third
parties and provided to
Strategia*



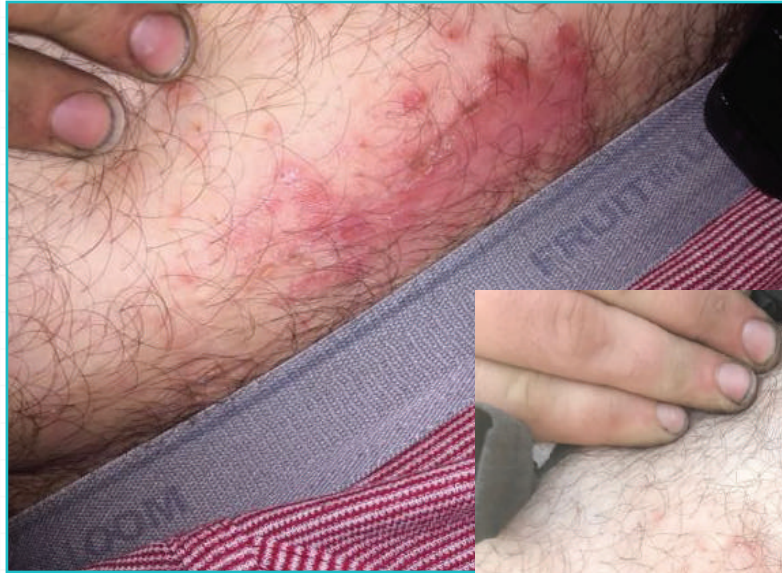

TOP: Patient suffering from
Psoriasis

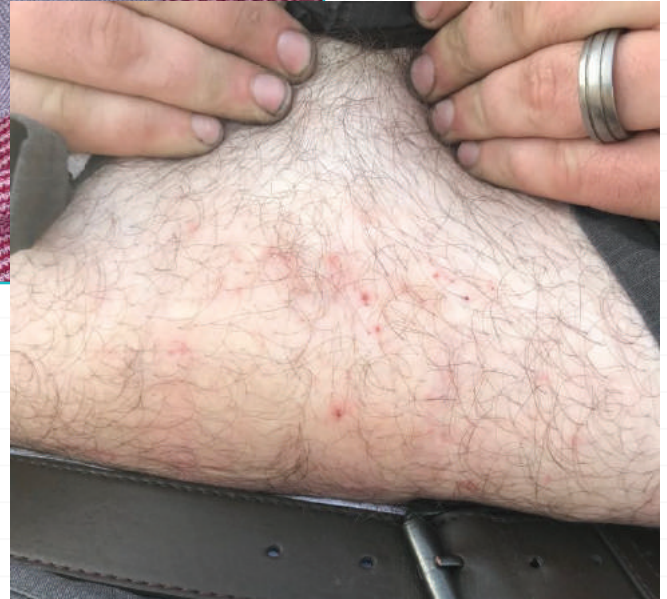

RIGHT: After self treatment with
Microsure Wound Care



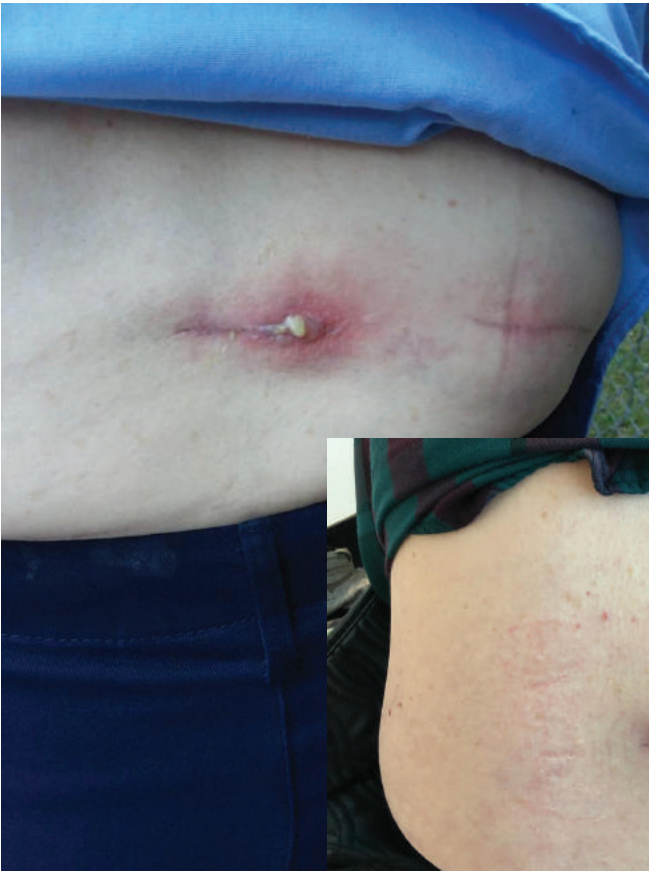

LEFT: Post surgical
incision with infection

BOTTOM: After self
treatment with Micosure
Wound Care





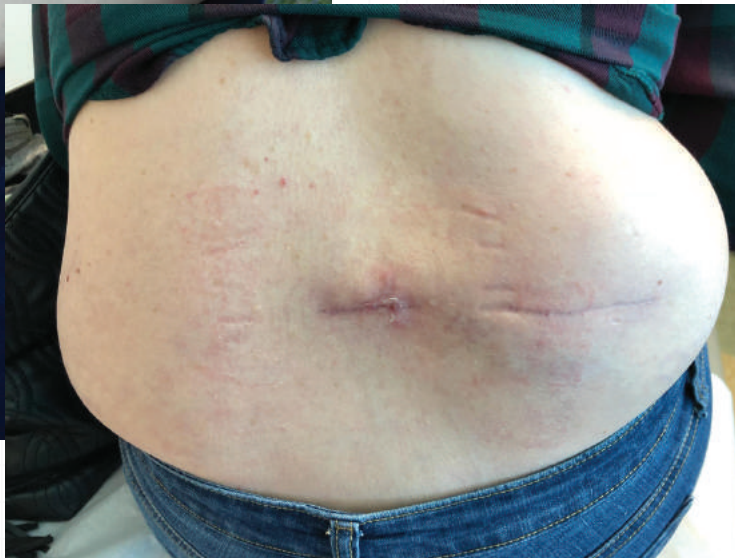

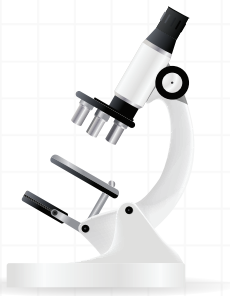

Investigative Research

*Test cases conducted by third
parties and provided to Strategia*

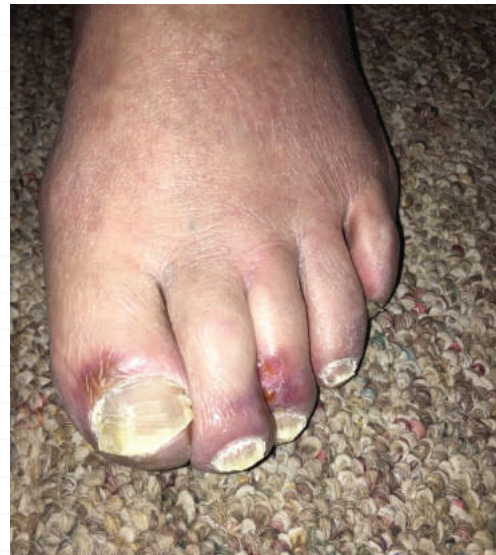

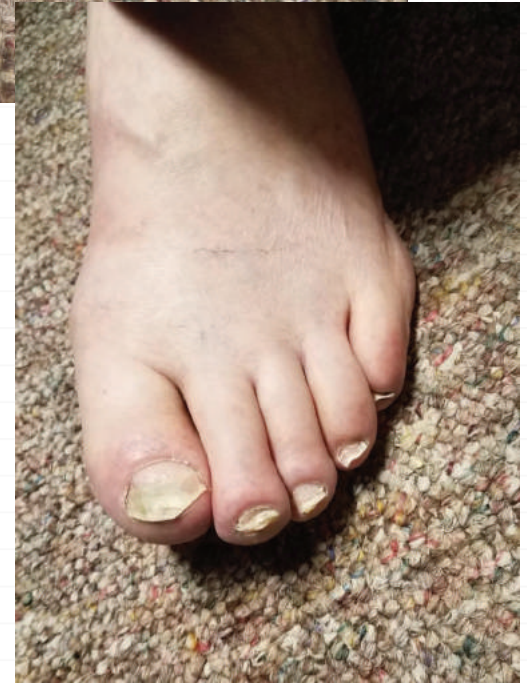

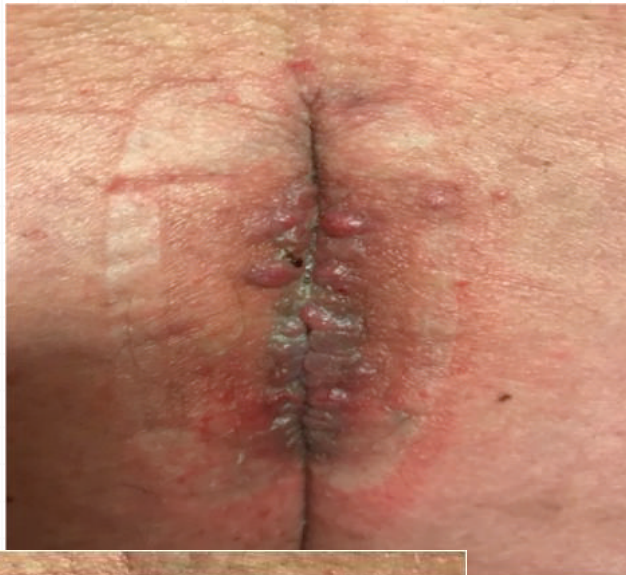

Top: Draining incision
since surgery 09-17-18

Left: Picture taken
11-15-18
Started microsure
11-01-18



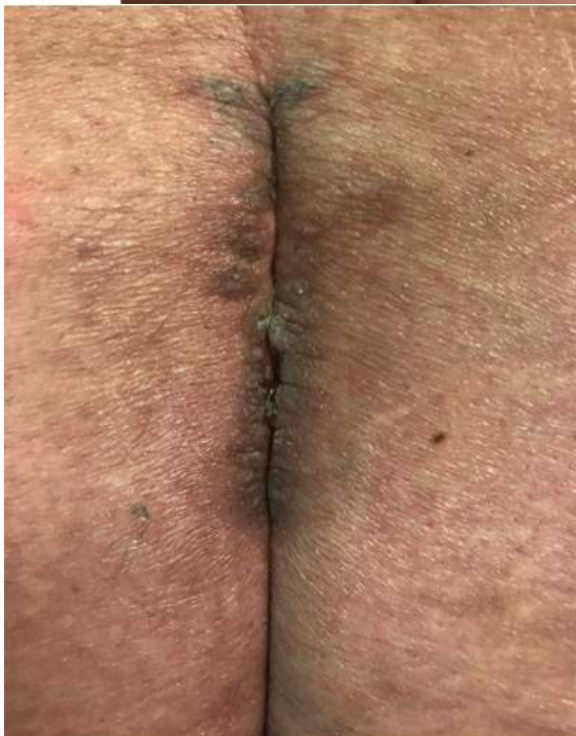

TOP: Patient suffered
complications from long-term
frostbite, classified as Raynaud's
disease. Daily application of
Microsure Wound Care restored
skin health after one month of
self treatment.





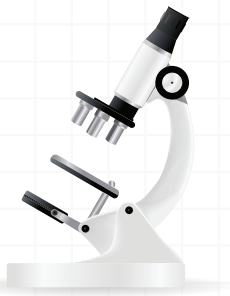

Investigative Research

*Test cases conducted by third
parties and provided to Strategia*



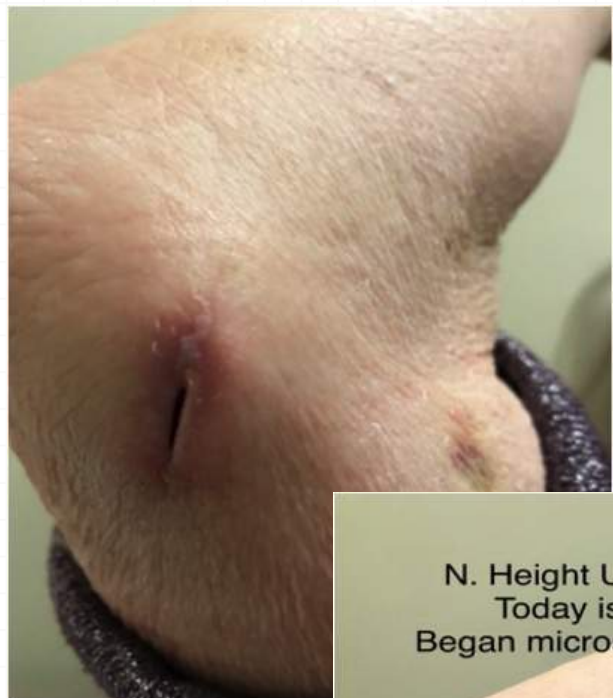

Left: Nerve incision picture
10-25-18

Bottom: Started microsure
10-25-18
This picture taken 11-08-18



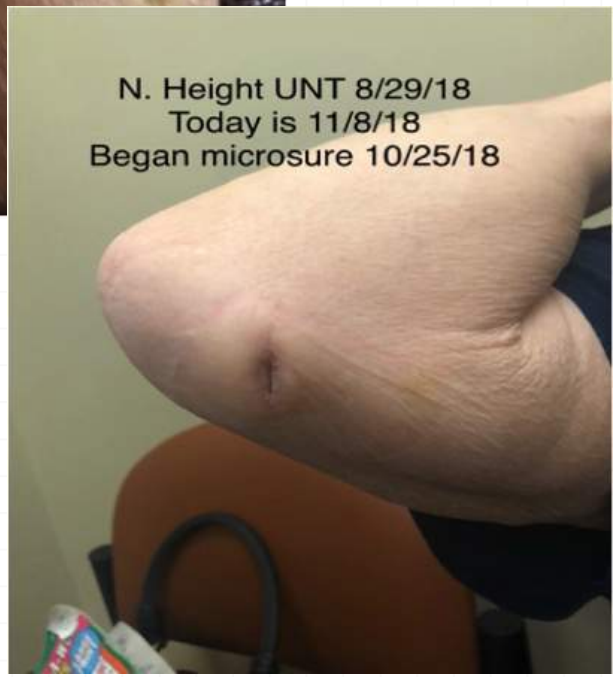

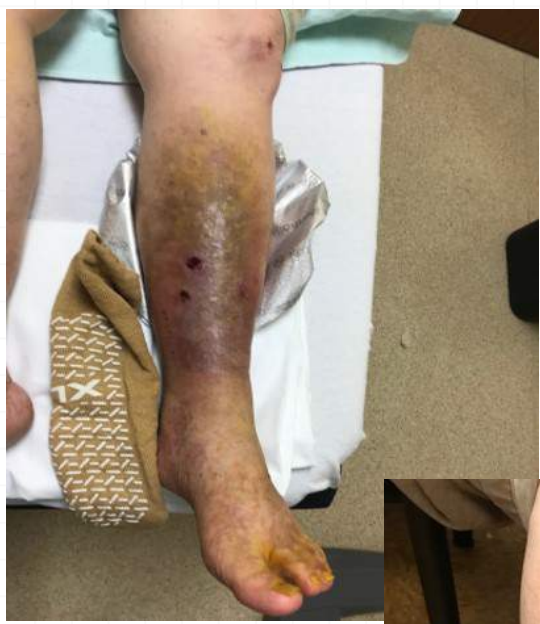

Top: 02-04-19 Baseline
picture before treatment

Right: Started microsure
02-04-19
This picture taken
02-11-19





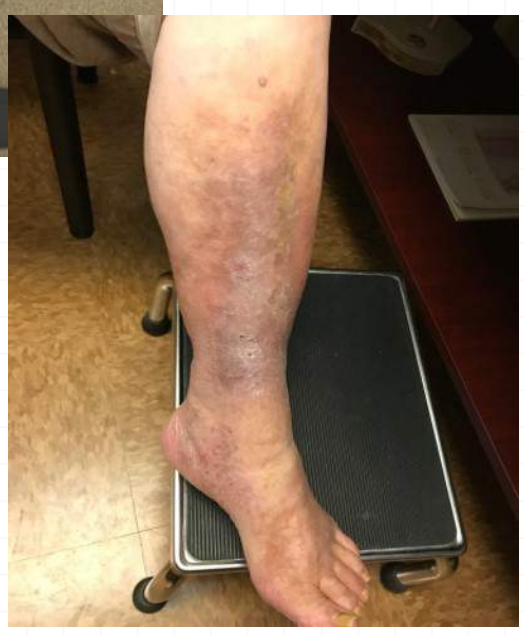

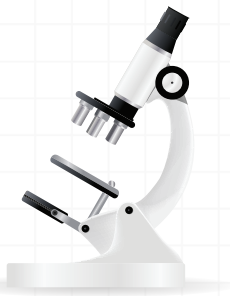

Investigative Research

*Test cases conducted by third
parties and provided to Strategia*

Right:
Patient with
non-healing ulcer
after 5 years



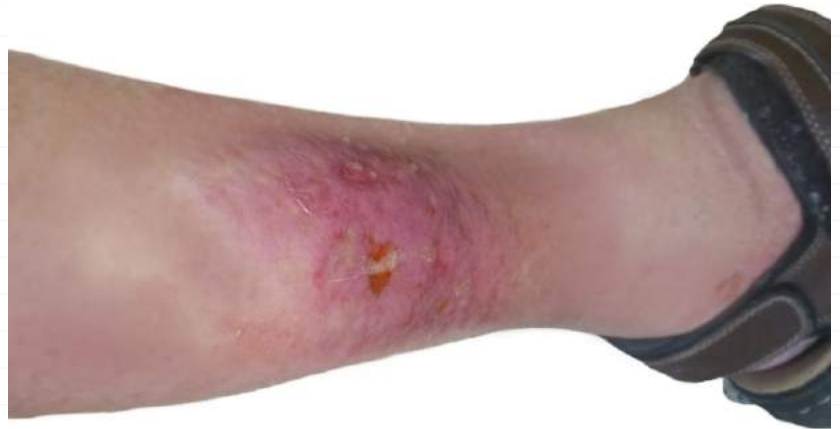

Right:
After Two Weeks of
self treatment with
Microsure



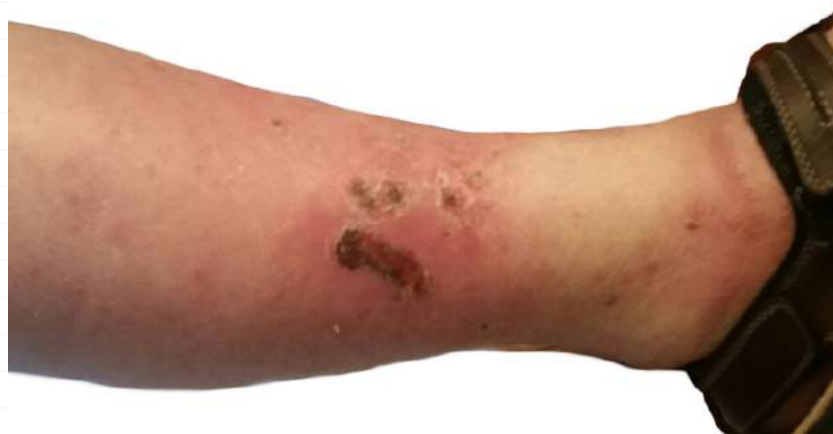

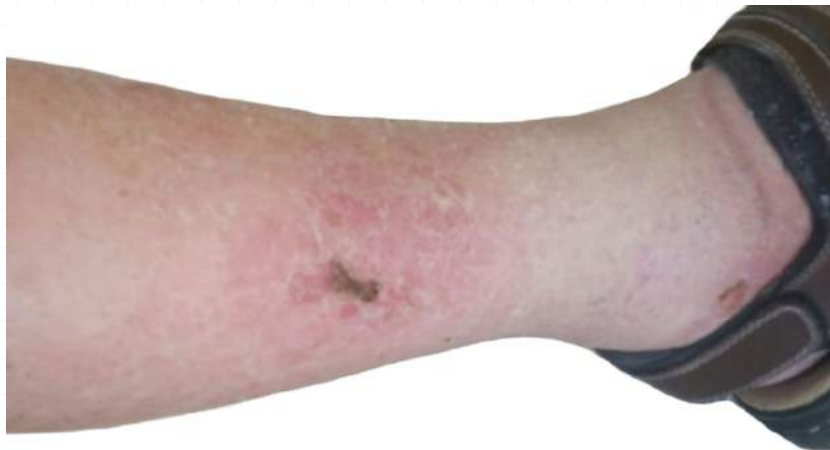

Left:
After Four Weeks of
self treatment with
Microsure

